



CEREC Smile Makeover



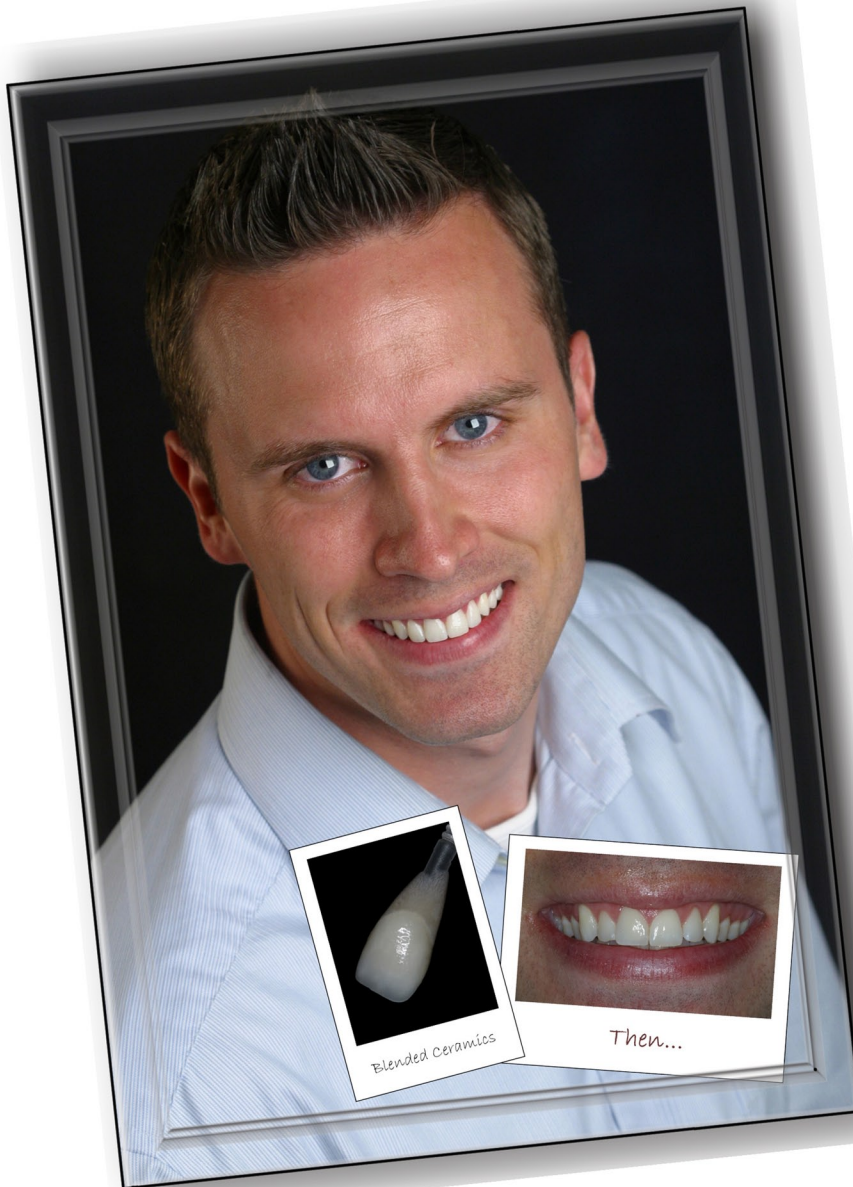

Smile Makeover. This smile makeover included the maxillary four incisors and premolars. The client's objective was to align the incisors, narrow the centrals and widen the buccal corridors. Final IPS Empress CAD veneers were glazed and the incisors layered for characterized edge effects.