



## CEREC Precision of Fit

This case was published in PPAD. You may download a pdf file of this article from [www.cadstar.org](http://www.cadstar.org) and other articles written by Dr. James Klim.



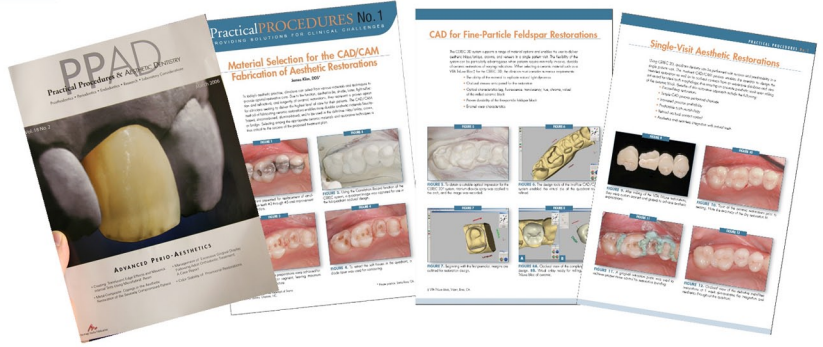

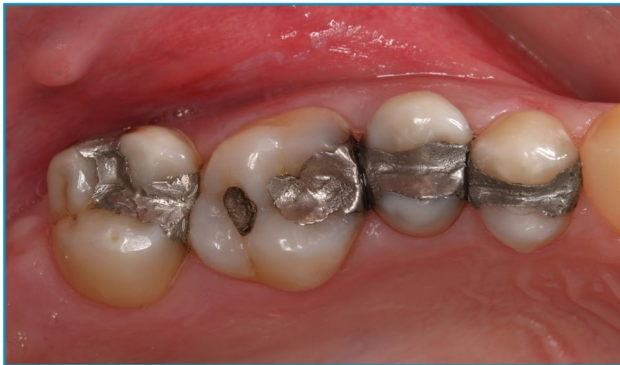

**Figure 1.** Caries on buccal of #2 and #4. Client desired amalgam removal and alignment of buccal corridors.



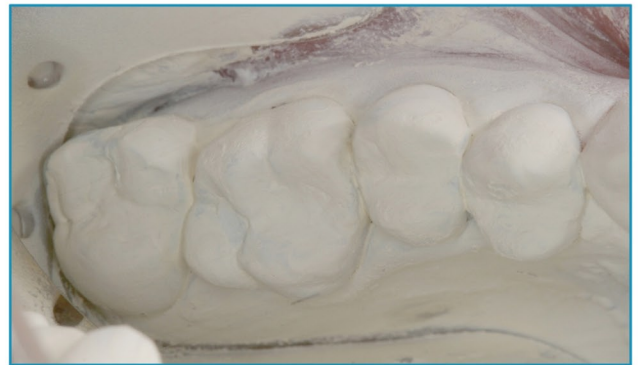

**Figure 2.** Following occlusion equilibration, quadrant is digitally scanned for Correlation reproduction.



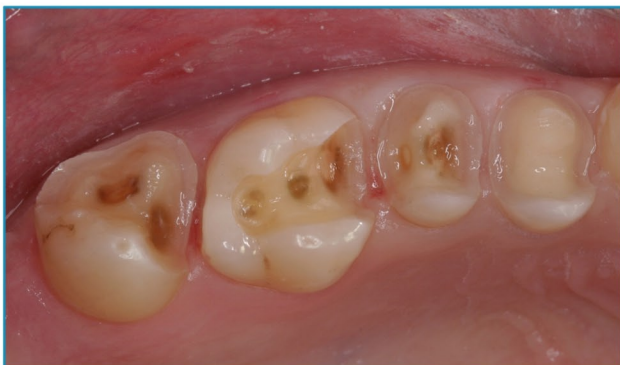

**Figure 3.** Conservative preparations and removal of caries and amalgam on cervical buccal of #2 and #4. Tissue retraction with diode laser.



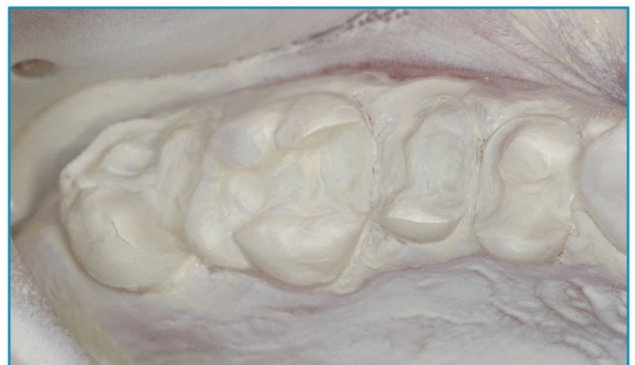

**Figure 4.** Quadrant is prepared with Contrast Spray for digital scan to computer.