



CEREC Quadrants Happen



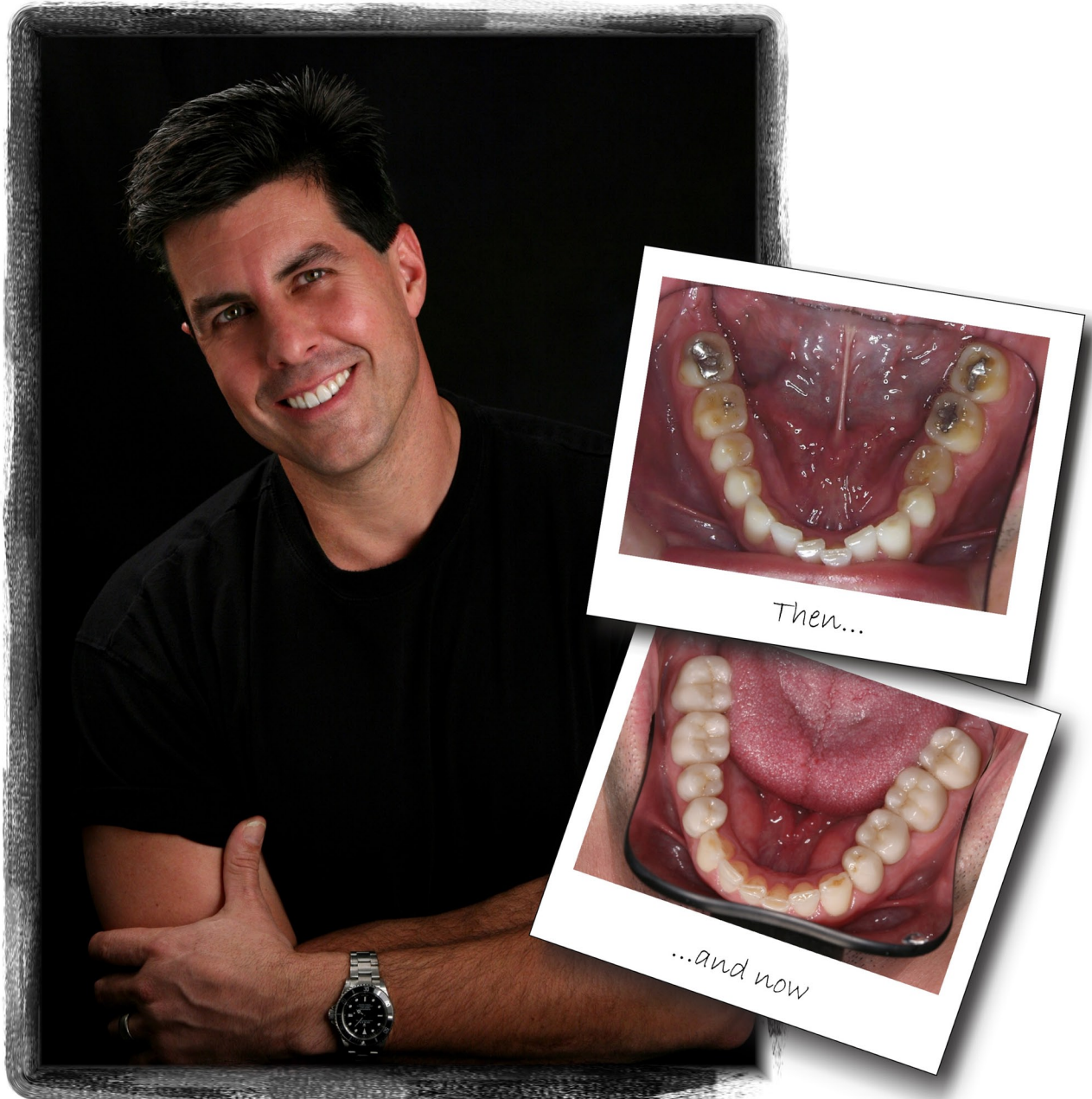

Quadrant CEREC. Eric is enjoying his new bite. With history of chronic bruxing, the occlusal enamel on the posterior teeth had worn to the dentin. Following lower jaw stabilization and bite repositioning, lower posterior teeth were prepared with minimal shaping. IPS Empress CAD onlays were designed, milled, and bonded into place. Eric is no longer grinding and free of head and neck pain.